## Ultrasound for Critical Care Physicians: Now My Heart Is Still Somewhat Full

# Krystal Chan, MD Bilal Jalil, MD

Department of Internal Medicine
University of New Mexico School of Medicine
Albuquerque, NM USA

A 48-year-old man with a history of hypertension, intravenous drug abuse, hepatitis C, and cirrhosis presented with 1 day of melena and hematemesis. While in the Emergency Department, the patient was witnessed to have approximately 700 mL of hematemesis with tachycardia and hypotension. The patient was admitted to the Medical Intensive Care Unit for hypotension secondary to acute blood loss. He was found to have a decreased hemoglobin, elevated international normalized ratio (INR), and sinus tachycardia. A bedside echocardiogram was performed.

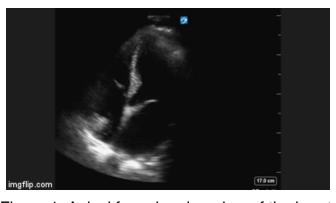

Figure 1. Apical four chamber view of the heart.

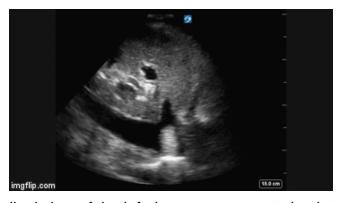

Figure 2. Longitudinal view of the inferior vena cava entering into the right atrium.

What is the **best explanation** for the echocardiographic findings shown above?

- 1. Atrial Fibrillation
- 2. Atrial Myxoma
- 3. Cardiac Lymphoma
- 4. Tricuspid Valve Endocarditis
- 5. Tumor thrombus

#### Correct!

### 5. Tumor Thrombus

The echocardiogram shows a large solid echogenic mass in the right atrium. The mass seems to originate from the origin of the inferior vena cava / right atrial junction (Figure 3).

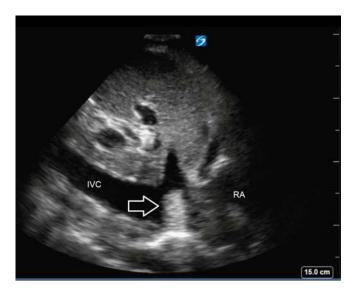

Figure 3. Still image of longitudinal inferior vena cava with arrow pointing to tumor thrombus and inferior vena cava (IVC) and right atrium (RA) labeled.

The right atrium is normal in size. There does not seem to be compromise the tricuspid valve. The right ventricle is normal in size and function. The left atrium and ventricle are also normal in size and function. The estimated ejection fraction is >70%. The imaging is most compatible with a tumor thrombus extending from the inferior vena cava. Myxomas normally originate from the intra-atrial septum or valve. Renal cell carcinoma and hepatocellular carcinoma are the most common tumors that spread to the heart via the inferior vena cava.

The patient was found to have esophageal varices requiring 12 bands by gastroenterology. Multiphase magnetic resonance imaging demonstrated a large arterially enhancing mass with smaller satellite lesions diagnostic of hepatocellular carcinoma. Additionally, there was direct extension of a large volume tumor thrombus into the right portal vein, which was also noted in the intrahepatic Inferior Vena Cava

extending into the right atrium. The patient's alpha- fetoprotein level was normal, consistent with non-secreting hepatocellular carcinoma.

Twenty five percent of cardiac masses are found to be atrial myxomas with the majority of masses being benign (1). This patient's history of hepatitis C cirrhosis increased his risk of malignancy. At present, there is no expert consensus for management of tumor thrombus that is extending into the right atrium (2). Palliative resection may be necessary owing to hemodynamic compromise, but the prognosis remains very poor. In multiple case reports of tumor thrombus resection, there was no improvement in survival or outcomes (3,4). At this time, it is uncertain that resection of tumor thrombus will yield any additional benefit to our patient.

#### References

- Odim J, Reehal V, Laks H, Mehta U, Fishbein MC. Surgical pathology of cardiac tumors. Two decades at an urban institution. Cardiovasc Pathol. 2003 Sep-Oct;12(5):267-70. [CrossRef] [PubMed]
- 2. Silvestri F, Bussani R, Pavletic N, Mannone T. Metastases of the heart and pericardium. G Ital Cardiol. 1997 Dec;27(12):1252-5. [PubMed]
- Wakayama K, Kamiyama T, Yokoo H, Kakisaka T, Kamachi H, Tsuruga Y, Nakanishi K, Shimamura T, Todo S, Taketomi A. Surgical management of hepatocellular carcinoma with tumor thrombi in the inferior vena cava or right atrium. World J Surg Oncol. 2013 Oct 5;11:259. [CrossRef] [PubMed]
- 4. Ulus T, Birdane A, Dündar E, Tünerir B. Asymptomatic course of a metastatic mass completely filling the right atrium in a patient with hepatocellular carcinoma. Turk Kardiyol Dern Ars. 2012 Jan;40(1):52-4. [CrossRef] [PubMed]